# Combined orthodontic-periodontal treatment in periodontal patients with anteriorly displaced incisors

**Tian Cao**,<sup>a</sup> Li Xu,<sup>b</sup> Jie Shi,<sup>c</sup> and Yanheng Zhou<sup>d</sup> *Beijing, China* 

Introduction: Flared and elongated incisors are associated with different types of periodontal bone defects, usually horizontal. Combined orthodontic-periodontal treatment is being used in periodontal patients with anterior displacement of the incisors. The purpose of this study was to investigate the changes in periodontal health and the shape of bone defects in the incisors after such combined treatment. Methods: Fourteen adults were included in the study. In total, 56 elongated maxillary incisors with horizontal bone defects received orthodontic-periodontal treatment with circumferential supracrestal fibrotomy. To improve bone morphology, periodontal regenerative surgery and guided tissue regeneration were performed on the anterior teeth with angular bone defects after orthodontic treatment. Cone-beam computed tomography scans were taken before treatment (T0), at the end of the orthodontic intrusion (T1), and 6 months after the guided tissue regeneration surgery (T2). Probing pocket depth and clinical attachment loss were examined at T0, T1, and T2. The data were analyzed using paired t tests. **Results:** From T0 to T1, clinical attachment loss decreased significantly by 0.29 mm (P < 0.05). The distance from the cementoenamel junction to the marginal bone crest decreased by 0.66 mm (P < 0.05). The labial side of alveolar bone thickness increased by 0.54 mm (P < 0.05), and the lingual side of alveolar bone thickness decreased by 0.46 mm (P < 0.05). The shape of the bone defect was changed from horizontal to vertical on some teeth. From T1 to T2, both probing pocket depth and clinical attachment loss improved significantly, and the radiographic examinations showed bone redepositions of 2.15  $\pm$  0.68 mm (P <0.05) vertically and 1.44  $\pm$  0.92 mm (P <0.05) horizontally. The distance from the most apical point of the bone defect to the cementoenamel junction after combined treatment decreased by 2.11  $\pm$  1.30 mm (P < 0.05). Conclusions: Combined orthodontic-periodontal treatment improved the periodontal conditions of the defective bone sites. Bone morphology, altered by orthodontic intrusion with fibrotomy, can improve the results of subsequent guided tissue regeneration. (Am J Orthod Dentofacial Orthop 2015;148:805-13)

Periodontitis is a common disease in patients visiting the dental clinic. Periodontal disease leads to the loss of supporting structures. When the supporting structures that maintain the physiologic tooth position are disturbed by periodontal disease, patients can have pathologic tooth migration, such as proclination, diastema, rotation, extrusion, and drifting.<sup>1</sup> Periodontitis with anteriorly displaced incisors not only causes premature contact of occlusion, but also accelerates the loss of periodontal supporting structures and negatively affects dental esthetics. In the treatment of these patients, orthodontic movement is often required.<sup>2</sup>

Periodontal regeneration can be described as de novo cementogenesis, osteogenesis, and regeneration of newly formed fibers in both newly formed cementum and alveolar bone. With adequate orthodontic-periodontal coordination, it is possible to reestablish a healthy and functional dentition.<sup>3</sup> Orthodontic tooth movement is a process of occlusive reconstruction with alveolar bone remodeling and bone morphology changes. The bone loss during intrusion of teeth, inducing enlargement of the periodontal ligament space at the cervical area or deepening of the periodontal

From the School and Hospital of Stomatology, Peking University, Beijing, China. <sup>a</sup>Postgraduate student, Department of Orthodontics.

<sup>&</sup>lt;sup>b</sup>Professor, Department of Periodontics.

<sup>&</sup>lt;sup>c</sup>Orthodontist, Department of Orthodontics.

<sup>&</sup>lt;sup>d</sup>Professor and director, Department of Orthodontics.

All authors have completed and submitted the ICMJE Form for Disclosure of Potential Conflicts of Interest, and none were reported.

Address correspondence to: Jie Shi, Department of Orthodontics, School and Hospital of Stomatology, Peking University, No 22, Zhong Guan Cun Southern Street, Beijing 100081, China; e-mail, sjlily@yeah.net.

Submitted, October 2014; revised and accepted, May 2015. 0889-5406/\$36.00

Copyright © 2015 by the American Association of Orthodontists. http://dx.doi.org/10.1016/j.ajodo.2015.05.026

pockets, is attributable to displacement of junctional epithelium that would require resorption of marginal bone to preserve the periodontal width.<sup>4</sup>

Meanwhile, circumferential supracrestal fibrotomy therapy often reduces relapse in rotated teeth.<sup>5,6</sup> In recent years, it has been reported that orthodontic intrusion with circumferential supracrestal fibrotomy is an effective treatment for extrusion of anterior teeth. The circumferential supracrestal fibrotomy surgery controls the resorption of marginal bone after tooth intrusion, reducing the marginal bone loss. It may cause creation of a cone-shaped bone defect with the intrusion, so that the horizontal bone defect can be changed to angular. Clinically, periodontitis patients often have alveolar bone loss with 2 patterns: horizontal and vertical (angular). In angular bone loss, the resorption for one tooth sharing the septum is greater than that of the other tooth. Infrabony pockets, where the base of the pocket is apical to the alveolar crest, are associated with angular bone loss. Horizontal bone loss is the more common type of alveolar bone resorption. Bone is lost equally from the surfaces of 2 adjacent teeth, with the interproximal bone level remaining flat, and the deepest portion of the pocket located coronal to the alveolar crest.

It remains controversial whether orthodontic treatment can achieve new attachment.<sup>8,9</sup> Both guided tissue regeneration and grafting procedures are means of achieving periodontal regeneration. However, flaring and elongated incisors usually have horizontal bone defects, which are not suitable for periodontal regenerative procedures.<sup>10</sup> If the morphology of a bone defect can be changed from horizontal to angular by orthodontic treatment, guided tissue regeneration will enhance periodontal tissue improvement and longterm stability.<sup>11</sup>

The purpose of this study was to evaluate the efficacy of a clinical protocol involving combined orthodontic-periodontal treatment to achieve periodontal regeneration.

#### MATERIAL AND METHODS

In this study, 14 patients diagnosed with chronic periodontitis (11 women, 3 men), aged 22 to 41 years, were included in the treatment. This study was approved by the biomedical ethics committee of Peking University. All subjects signed an informed consent form before participating in the study.

The inclusion criteria were (1) no systemic disease; (2) good general health, with the women not pregnant or lactating; (3) nonsmoking status; (4) periodontal disease previously treated by scaling and root planing, and oral hygiene instructions; (5) good oral hygiene with

full-mouth plaque score  $\leq 15\%$  and full-mouth bleeding score <25% at baseline (TO); (6) migration and extrusion of maxillary anterior teeth caused by periodontal disease; (7) panoramic radiographs showing that the shapes of the bone defects were horizontal; and (8) a need for orthodontic treatment.

The treatment procedures were the following.

- Initial periodontal therapy. Therapy consisted of scaling, root planing, and oral hygiene instructions before orthodontic treatment. Patients were treated periodontally until the inflammation was resolved through control of bacterial biofilm and oral hygiene maintenance (full-mouth plaque score, ≤15%; full-mouth bleeding score, <25%).</li>
- 2. The conventional circumferential supracrestal fibrotomy technique consists of inserting a surgical blade into the gingival sulcus and severing the epithelial attachment surrounding the involved teeth. The blade also transects the transeptal fibers by interdentally entering the periodontal ligament space. All circumferential supracrestal fibrotomy surgeries were performed by the same periodontist (L.X.) during intrusive movement of the incisors once per month. At the same time, root planing was performed to prevent the formation of inflammatory granulation tissue around periodontal space.
- 3. For the orthodontic treatment, fixed appliances were placed on the maxillary incisors and first molars as anchorage. The patients were treated with an intrusive mechanism with a utility arch technique, made of 0.017  $\times$  0.025-in beta-titanium alloy wire to intrude and realign the migrated incisors and to obtain space closure (Fig 1); the appliances were loaded immediately after the first circumferential supracrestal fibrotomy. The forces used were light, 10 to 15 g per tooth, depending on the amount of residual periodontal support. After intrusion, the teeth other than the incisors and first molars were bonded to align and level the arch. During this period, the orthodontic appliance was adjusted every 4 weeks, and professional prophylaxis was performed at 3-month intervals. The active orthodontic treatments were continued for an average of 19 months. Thereafter, the fixed orthodontic appliances remained in the mouth until the guided tissue regeneration surgery.
- 4. Patients who had an angular bone defect around the maxillary incisors were included to receive guided tissue regeneration surgery. All teeth received periodontal regenerative surgery by the same periodontist.

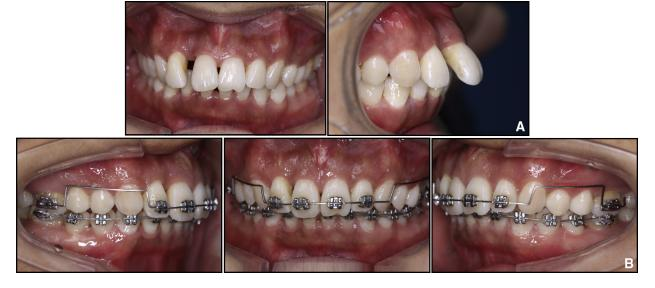

**Fig 1.** Intraoral images before and after orthodontic intrusion with circumferential supracrestal fibrotomy: **A**, frontal and lateral views of extruded anterior teeth after periodontal treatment; **B**, utility arch used to intrude and retract incisors.

5. At the end of treatment, all patients received a resinbonded splint on their lingual anterior teeth for retention.

To evaluate the changes in alveolar bone during maxillary incisor retraction, cone-beam computed tomography (CBCT) images were taken at TO, after orthodontic intrusion (T1), and 6 months after the guided tissue regeneration surgery (T2), which was undertaken in the same manner with the same machine (3D Accuitomo XYZ Slice View Tomograph; Morita, Tokyo, Japan). Exposure parameters were 60 kV, 3-5.5 mA based on patient size, and volume of  $40 \times 30$  mm with a full 17second scan rotation. Only the maxillary incisors were included in 1 imaged volume to decrease the radiation. The CBCT scans were taken for treatment purposes. The surgical procedure of guided tissue regeneration has strict indications. For the guided tissue regeneration treatment, we must obtain detailed information regarding the shape of the alveolar bone defect. CBCT images can provide better diagnostic and quantitative information than conventional radiography on periodontal bone levels in 3 dimensions.

Primary data reconstructions were performed using the acquisition software (i-Dixel) on the Accuitomo workstation, which provides axial, frontal, and sagittal views. Secondary reconstruction was then performed using the i-Dixel software to obtain a slice thickness and an interval of 1.0 mm.

Reconstructions were completed so that the long axis of the tooth became parallel to the axes of 2

perpendicular, vertical image planes (Fig 2). This provided optimal visualization of the tooth in the axial, coronal, and sagittal planes.

For the periodontal index examination, at T0 and T1, probing pocket depth and clinical attachment loss were determined with a williams probe (in millimeters) on each maxillary incisor. At T1 and T2, probing pocket depths and clinical attachment losses were assessed on the teeth that received the guided tissue regeneration surgery.

For the bone morphology measurements from T0 to T1, the following measurements were made.

- Marginal bone loss was assessed by measuring the distance from the marginal bone crest to the cementoenamel junction. Labial and palatal bone levels were measured in the sagittal plane, and mesial and distal bone levels were measured in the coronal plane (Fig 3).
- 2. The labial, palatal, and total alveolar bone thicknesses were assessed at the apical level in the sagittal plane (Fig 3).
- 3. If orthodontic intrusion changed a horizontal bone defect into a deep and narrow defect, the bone defect angle was measured. The angle was defined by 2 lines: the first line was between the bottom of the bone defect and the most coronal extension of the interproximal bone crest, and the second line was the root surface. Labial and palatal bone defects were measured in the sagittal plane, and mesial and distal bone defects were measured in the coronal plane (Fig 4).

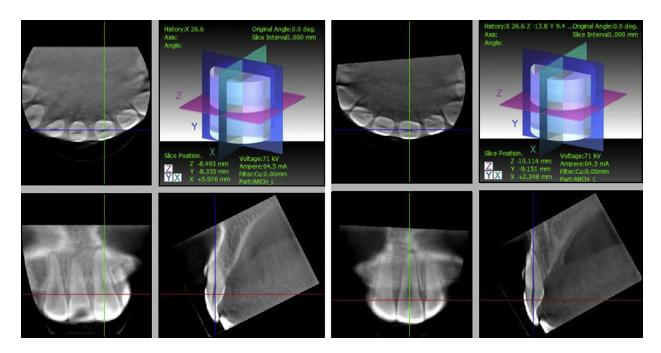

**Fig 2.** Secondary reconstruction: the long axis of the tooth was made parallel to the axes of 2 perpendicular, vertical image planes (*left*, before reconstruction; *right*, after reconstruction).

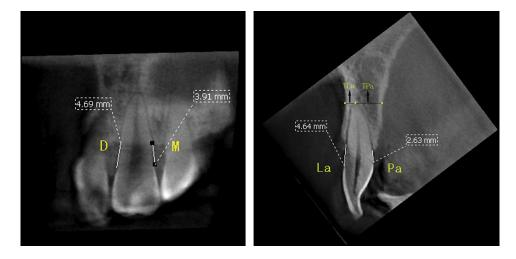

**Fig 3.** *M*, Mesial marginal bone level; *D*: distal marginal bone level; *La*, labial marginal bone level; *Pa*, palatal marginal bone level; *TLa* and *TPa*, thickness of the alveolar bone at the apical levels.

From T1 to T2, the changes of the infrabony defects after guided tissue regeneration were measured as follows. The vertical distance between the projection of the alveolar crest on the root surface and the most apical point of the bone defect, as well as the horizontal distance from the marginal bone crest and from the root surface, were assessed. Marginal bone loss on the infrabony defect site was assessed by the distance from the most apical point of the bone defect to the cementoenamel junction (Fig 4).

For both the T0 to T1 and the T1 to T2 stages, the radiographs were evaluated twice. One observer (T.C.) performed all measurements at a 2-week interval. The average of the 2 measurements was calculated.

# Statistical analysis

Pretreatment and posttreatment values of the parameters were compared. Statistical analyses were conducted using the Student *t* test for coupled data. *P* values <0.05 were considered statistically significant.

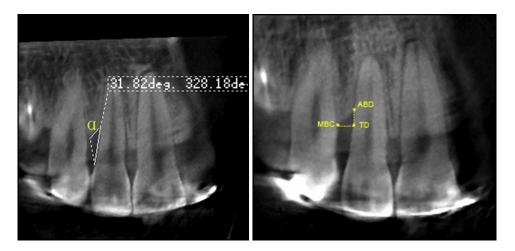

**Fig 4.** The bone defect angle ( $\alpha$ ) and infrabony defect measurement.

Measurement (mm)	ТО		T1		<i>T1-T0</i>			
	Mean	SD	Mean	SD	Mean	SD	t	Р
Mesial	5.05	1.61	4.28	1.25	-0.76	1.14	-4.232	< 0.001
Distal	5.42	1.70	4.69	1.45	-0.73	0.84	-5.547	< 0.001
Labial	4.62	1.20	4.09	1.35	-0.53	0.98	-3.264	0.002
Palatal	4.26	1.85	3.68	1.72	-0.58	1.19	-2.868	0.007
Mean	4.86	1.65	4.21	1.48	-0.66	1.04	-7.786	< 0.001
TLa	2.0	1.08	2.59	1.54	0.54	1.02	3.150	0.003
TPa	5.67	1.65	5.21	1.81	-0.46	1.22	-2.221	0.033
TLa + TPa	7.72	1.38	7.81	1.53	0.08	0.91	0.537	0.595
PPD	2.75	0.92	2.68	0.80	-0.07	0.75	-1.03	0.304
CAL	3.39	1.47	3.10	1.16	-0.29	0.17	-2.97	0.004

\**P* <0.05; <sup>†</sup>*P* <0.01.

The bone defect angle was recorded when changes in bone morphology were identified in the radiographic images.

# RESULTS

Table 1 shows the changes in periodontal health and shape in the alveolar bone, clinical attachment loss, and probing pocket depth from T0 to T1. There was a statistically significant improvement in clinical attachment loss with a 0.29-mm reduction, whereas probing pocket depth did not change significantly. For bone height, the marginal bone loss of the 4 surfaces decreased; the differences of 0.76, 0.73, 0.53, and 0.58 mm were all statistically significant. The mean marginal bone losses were 4.86 mm at T0 and 4.21 mm at T1; this difference was statistically significant. For bone thickness, the mean total alveolar bone thickness increased by 0.08 mm; this difference was not statistically significant. However, the labial thickness increased while the palatal

thickness decreased significantly. For bone morphology, there were 17 angular bone defects in 14 teeth in 8 patients at the completion of the orthodontic treatment (Fig 5, *A* and *B*). The 4 labial bone defect angles were 18.16°, 15.61°, 29.70°, and 15.79°. The 6 mesial bone defect angles were 25.11°, 31.89°, 34.38°, 26.88°, 36.38°, and 27.51°. The 7 distal bone defect angles were 24.80°, 39.74°, 30.93°, 31.75°, 20.70°, 20.13°, and 29.87°.

From T1 to T2, there were 9 teeth with angular bone defects that were included to receive guided tissue regeneration surgery (Fig 5, *C* and *D*). Table 11 shows the changes of in the infrabony defects after the guided tissue regeneration treatment. Table 11 shows a statistically significant improvement in probing pocket depth with a 2.89-mm reduction and clinical attachment loss with a 3.30-mm reduction (P < 0.05). The radiographic examinations showed bone redeposition amounts of 2.15  $\pm$  0.68 mm (P < 0.05) on the vertical defect

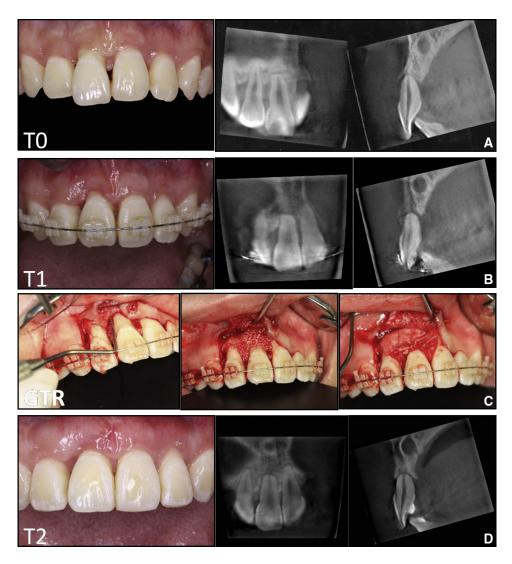

**Fig 5.** Intraoral and radiographic images at the different stages: **A**, T0, horizontal bone defect around the maxillary right incisor; **B**, T1, the treatment changed the morphology of the defect into a vertical, deep, and narrow defect; **C**, guided tissue regeneration surgery; **D**, T2, photos and CBCT images after the combined orthodontic-periodontal regenerative surgery treatment.

dimension and 1.44  $\pm$  0.92 mm (*P* <0.05) on the horizontal dimension. The distance from the most apical point of the bone defect to the cementoenamel junction after combined treatment decreased by 2.11  $\pm$  1.30 mm (*P* <0.05).

#### DISCUSSION

The purpose of this study was to evaluate the efficacy of a clinical protocol involving combined orthodonticperiodontal treatment to achieve periodontal regeneration. CBCT scans were used for the evaluation of the effects of the combined treatment by measuring maxillary alveolar bone morphology. CBCT images provide better diagnostic and quantitative information on periodontal bone levels in 3 dimensions than conventional radiography.<sup>12,13</sup> CBCT is as accurate as direct measurements with a periodontal probe and as reliable as radiographs for interproximal areas. Although 2-dimensional radiography is useful for interproximal lesions, its limitation was anticipated during early investigations, compromising its diagnostic value for periapical and periodontal diseases. A study examined the accuracy of CBCT for the measurement of osseous periodontal defects created in dry skulls.<sup>14</sup> Direct caliper measurements of the defects were compared to test the modalities of bone measurements using a periodontal probe, periapical radiographs,

Table II. Changes of the infrabony defects at T1 and T2													
	T1		Τ2		T2-T1								
Measurement (mm)	Mean	SD	Mean	SD	Mean	SD	t	Р					
PPD	5.91	1.05	3.02	1.09	-2.89	1.16	-16.92	0.000*					
CAL	7.02	1.81	3.83	1.55	-3.30	1.57	-13.79	0.000*					
CEJ-ABD	6.28	0.85	4.17	1.18	-2.11	1.30	-4.307	0.005*					
TD-ABD	4.28	0.89	2.12	1.27	-2.15	0.68	-8.329	0.000*					
MBC-TD	3.56	0.63	2.11	0.60	-1.44	0.92	-4.727	0.001*					

*PPD*, Probing pocket depth; *CAL*, clinical attachment loss; *CEJ-ABD*, distance from the most apical point of the bone defect (ABD) to the cementoenamel junction (CEJ); *TD-ABD*, vertical distance between the projection of the alveolar crest on the root surface (TD) and the most apical point of the bone defect (ABD); *MBC-TD*, horizontal distance from the marginal bone crest (MBC) to the TD. \*P < 0.01.

and CBCT. All of the defects were detected with CBCT, but only 67% of them were diagnosed using periapical radiographs, because buccal and lingual defects were not visible on 2-dimensional periapical radiographs. In this ex-vivo study, there were no statistical differences in the investigated measurements between the tested modalities. So, when buccal and lingual defects cannot be diagnosed with radiography, CBCT is a superior technique.

The possibility of a combined orthodonticperiodontal approach for treating migrated incisors was evaluated. The results showed marked improvements in both clinical and radiological parameters. In this study from T0 to T1, the lack of marked deterioration in the mean probing depth suggested the achievement of periodontal health at T1. Furthermore, the circumferential supracrestal fibrotomy surgery had no negative effect on periodontal tissues, and the decrease in clinical attachment loss of 0.29 mm suggested an improvement in periodontal health. This finding was supported by the radiographic evidence. From T0 to T1, we aimed to intrude the incisors and change the shape of the bone defects to angular from horizontal with orthodontic treatment and circumferential supracrestal fibrotomy. We used CBCT to evaluate maxillary alveolar bone morphology. This study showed that not only the distal and mesial marginal bones, but also the labial and palatal bones had increased. The marginal bone loss decreased by 0.66 mm (mean). The marginal bone loss parameter can be used to estimate the amount of the root inside the marginal bone; it has been used to evaluate the effective intrusion of the incisors. The bone gain shows that the teeth had been intruded significantly, confirming the possibility of moving the teeth vertically into the bone.<sup>15-17</sup> Although the decreases in marginal bone loss after orthodontic intrusion with circumferential supracrestal fibrotomy were statistically significant, further studies are warranted to substantiate the clinical significance of such treatment.

Our results indicate that total alveolar bone thickness was maintained after orthodontic treatment. However, the apex of the root was repositioned. The results demonstrated a significant increase ( $0.54 \pm 1.02 \text{ mm}$ ) in labial bone thickness at the apical level, whereas there was a decrease ( $0.46 \pm 1.22 \text{ mm}$ ) in palatal bone thickness. Therefore, the root apex moved closer to the center of the alveolar ridge. This is similar to the findings of Yodthong et al.<sup>18</sup>

The alveolar bone crest is relatively flat in the posterior and more convex and pointed in the anterior. Thus, the resorption of incisors always manifests with horizontal bone loss.<sup>19</sup> However, we found an interesting phenomenon in our study. The shape of the bone defect changed to angular from horizontal in some of the teeth examined. The finding that resorption occurred only on the periodontal side of the alveolar bone indicates creation of a cone-shaped bone defect together with the intrusion. The shape of the bone defect changed because the circumferential supracrestal fibrotomy decreased the marginal bone loss during tooth intrusion. The results are consistent with the findings of Shi et al,<sup>20</sup> who analyzed 16 periodontal patients with anteriorly displaced teeth. The patients were randomly divided into groups with and without circumferential supracrestal fibrotomy followed by orthodontic intrusion. Orthodontic treatment with circumferential supracrestal fibrotomy resulted in an increase in the height of the crest bone. A statistically significant difference was found between the circumferential fibrotomy and the nonfibrotomy groups.

The most successful periodontal regeneration process is guided tissue regeneration. However, guided tissue regeneration has strict indications: narrow 2-wall or 3-wall infrabony defects.<sup>21</sup>

Thus, if orthodontic intrusion can transform a horizontal bone defect into a deeper and narrower defect, it will enhance regeneration of the periodontium through guided tissue regeneration. In our study, 14

teeth had angular bone defects from the pretreatment horizontal bone loss. The bone defect angles were from 15.61° to 39.74°, demonstrating the benefit of guided tissue regeneration. These teeth had the following characteristics: the tooth was intruded singly or there was a large space between the teeth with serious flaring before the orthodontic treatment. For these teeth, guided tissue regeneration surgery should be considered next. The 8 patients with 9 teeth diagnosed by CBCT with angular defects were included for the surgery. From T1 to T2, the radiographic examinations showed bone fill amounts of 2.15  $\pm$  0.68 mm on the vertical defect dimension and 1.44  $\pm$  0.92 mm on the horizontal dimension. The distance from the most apical point of the bone defect to the cementoenamel junction decreased by 2.11  $\pm$  1.30 mm.

The combined therapy, consisting of orthodontic intrusion with circumferential supracrestal fibrotomy and guided tissue regeneration, resulted in the realignment of the treated incisors with radiologic bone redeposition. Some authors found that tooth intrusion might deepen the defect and improve blood circulation,<sup>22,23</sup> which can provide a better environment for guided tissue regeneration procedures.<sup>11,24</sup> This procedure is thought to be the alternative to rebuilding the bone and periodontal architecture by providing increased mesenchymal cells, which, in the presence of osteoinductive factors, differentiate into cells capable of regenerating the periodontal structures.<sup>11</sup>

This article emphasizes a treatment philosophy: a team approach is essential in designing a treatment plan that allows the orthodontist to favorably change the morphology of a defect, because the defect shape is a critical factor in the success of the regeneration process. Combined orthodontic-periodontal regenerative surgery treatment is effective for patients with a horizontal bone defect (Fig 5). The height of the alveolar bone was increased significantly, and the periodontal index was greatly improved.

# CONCLUSIONS

In this study, we reported a combined orthodonticperiodontal treatment method. The importance of the team approach in achieving the best possible results in the management of adult orthodontic patients with bone loss cannot be overstated. This study showed that orthodontic intrusion with circumferential supracrestal fibrotomy improved the periodontal support for the displaced incisors by repositioning the root apex and changing the morphology of the bone crest from horizontal to angular, leading to the increase of labial bone thickness and enhancement of the guided tissue regeneration outcome. For one elongated anterior tooth, or anterior teeth with ample space between them, alveolar bone remodeling via orthodontic intrusion with circumferential supracrestal fibrotomy followed by combined orthodontic-guided tissue regeneration treatment may be an optimal solution.

### REFERENCES

- Martinez-Canut P, Carrasquer A, Magan R, Lorca A. A study on factors associated with pathologic tooth migration. J Clin Periodontol 1997;24:492-7.
- 2. Hazan-Molina H, Levin L, Einy S, Aizenbud D. Aggressive periodontitis diagnosed during or before orthodontic treatment. Acta Odontol Scand 2013;71:1023-31.
- Reichert C, Hagner M, Jepsen S, Jager A. Interfaces between orthodontic and periodontal treatment: their current status. J Orofac Orthop 2011;72:165-86.
- Melsen B. Tissue reaction to orthodontic tooth movement—a new paradigm. Eur J Orthod 2001;23:671-81.
- 5. Edwards JG. A surgical procedure to eliminate rotational relapse. Am J Orthod 1970;57:35-46.
- **6.** Edwards JG. A long-term prospective evaluation of the circumferential supracrestal fiberotomy in alleviating orthodontic relapse. Am J Orthod Dentofacial Orthop 1988;93:380-7.
- Liu XF, Pan XG, Shu R. A preliminary study of combined periodontal-orthodontic approach for treating labial displacement of incisors in patients with periodontal diseases. Shanghai Kou Qiang Yi Xue 2008;17:264-6.
- Melsen B, Agerbaek N. Can attachment gain be achieved by means of orthodontic measures? Prakt Kieferorthop 1991;5:11-6.
- Polson A, Caton J, Polson AP, Nyman S, Novak J, Reed B. Periodontal response after tooth movement into intrabony defects. J Periodontol 1984;55:197-202.
- Scantlebury T, Ambruster J. The development of guided regeneration: making the impossible possible and the unpredictable predictable. J Evid Based Dent Pract 2012;12(3 Suppl):101-17.
- Rabie AB, Gildenhuya R, Boisson M. Management of patients with severe bone loss: bone induction and orthodontics. World J Orthod 2001;2:142-53.
- Adibi S, Zhang W, Servos T, O'Neill PN. Cone beam computed tomography in dentistry: what dental educators and learners should know. J Dent Educ 2012;76:1437-42.
- Lund H, Grondahl K, Grondahl HG. Cone beam computed tomography evaluations of marginal alveolar bone before and after orthodontic treatment combined with premolar extractions. Eur J Oral Sci 2012;120:201-11.
- 14. Misch KA, Yi ES, Sarment DP. Accuracy of cone beam computed tomography for periodontal defect measurements. J Periodontol 2006;77:1261-6.
- **15.** Oh SL. An interdisciplinary treatment to manage pathologic tooth migration: a clinical report. J Prosthet Dent 2011;106:153-8.
- Closs LQ, Gomes SC, Oppermann RV, Bertoglio V. Combined periodontal and orthodontic treatment in a patient with aggressive periodontitis: a 9-year follow-up report. World J Orthod 2010; 11:291-7.
- Maeda S, Maeda Y, Ono Y, Nakamura K, Sasaki T. Interdisciplinary treatment of a patient with severe pathologic tooth migration caused by localized aggressive periodontitis. Am J Orthod Dentofacial Orthop 2005;127:374-84.
- Yodthong N, Charoemratrote C, Leethanakul C. Factors related to alveolar bone thickness during upper incisor retraction. Angle Orthod 2013;83:394-401.

# Cao et al

- **19.** Reichert C, Deschner J, Kasaj A, Jager A. Guided tissue regeneration and orthodontics. A review of the literature. J Orofac Orthop 2009;70:6-19.
- **20.** Shi J, Zhou Y, Fu M. Computer tomography study on periodontal patients with anterior displaced teeth before and after combined orthodontic-periodontal treatment. Beijing Da Xue Xue Bao 2003;35:659-62.
- 21. Ivanovski S. Periodontal regeneration. Aust Dent J 2009;54(Suppl 1):S118-28.
- Vandevska-Radunovic V, Kristiansen AB, Heyeraas KJ, Kvinnsland S. Changes in blood circulation in teeth and supporting tissues incident to experimental tooth movement. Eur J Orthod 1994;16:361-9.
- Ericsson I, Thilander B, Lindhe J, Okamoto H. The effect of orthodontic tilting movements on the periodontal tissues of infected and non-infected dentitions in dogs. J Clin Periodontol 1977;4:278-93.
- 24. Rabie AB, Dan Z, Samman N. Ultrastructural identification of cells involved in the healing of the intramembranous and endochondral bones. Int J Oral Maxillofac Surg 1996;25:383-8.